Changes in the Lip Over Time

Full philtral columns

Upper- to lower-lipheight ratio: 1 to 1.618

Full tubercles of the lip

Structured oral commissures

Lip projection



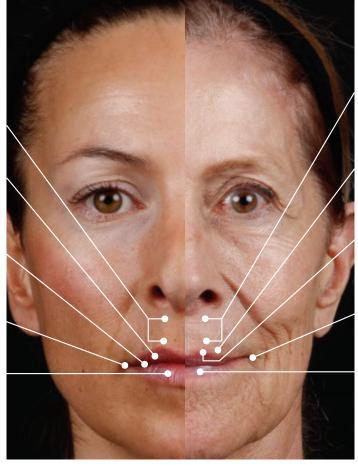

Daughter

Mother

Structural loss of the philtral columns and Cupid's bow

Lengthening of the white lip

Loss of lip projection

Downturn of the oral commissures

Lip thinness, caused by depleted volume